

CATARACT SURGERY



BEFORE

AFTER

This Rottweiler experienced rapidly blinding cataracts due to diabetes mellitus. Routine cataract removal was performed via phacoemulsification to restore clarity and an artificial lens was placed in each eye to improve acuity.



CATARACT SURGERY



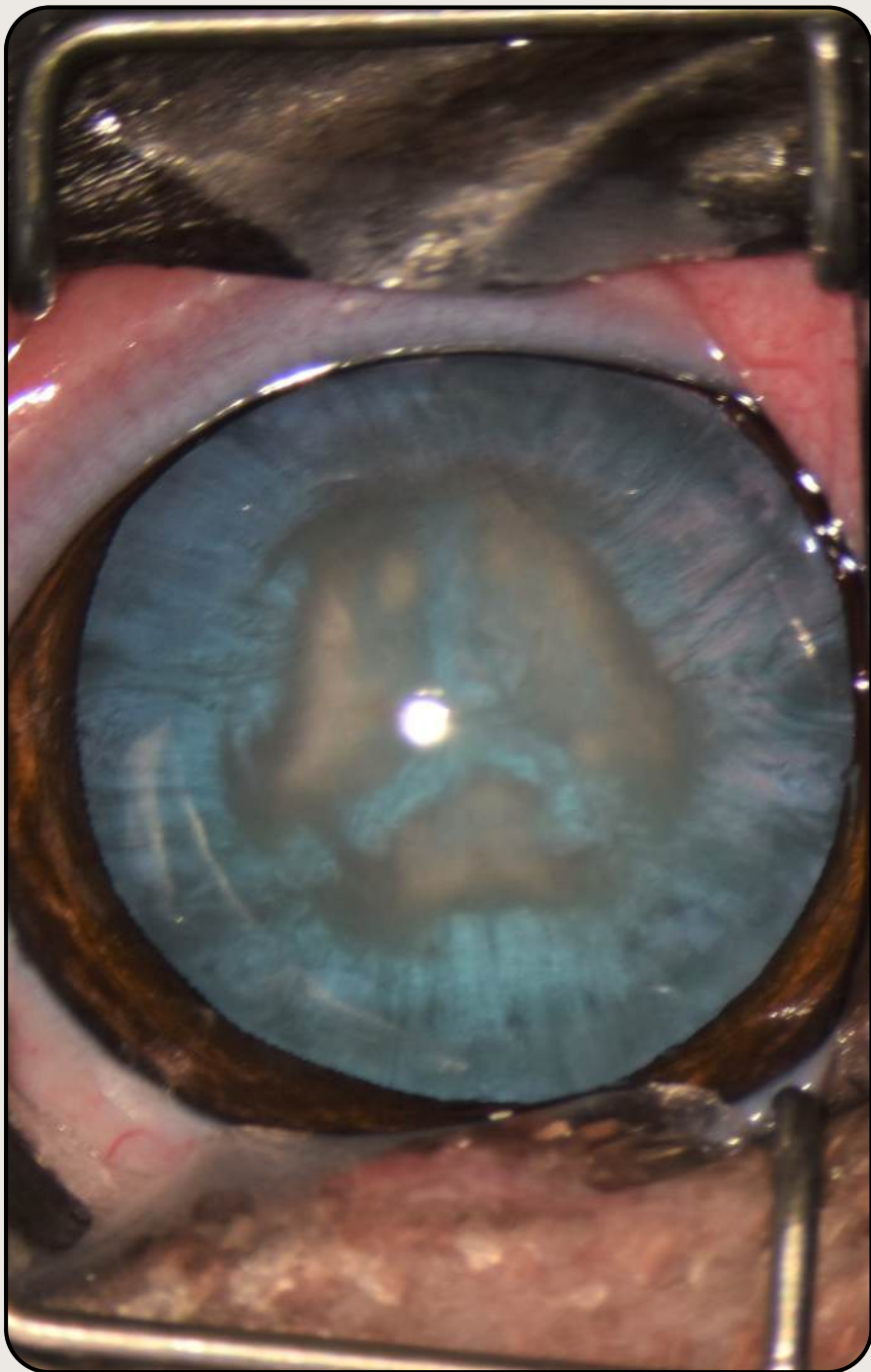

BEFORE



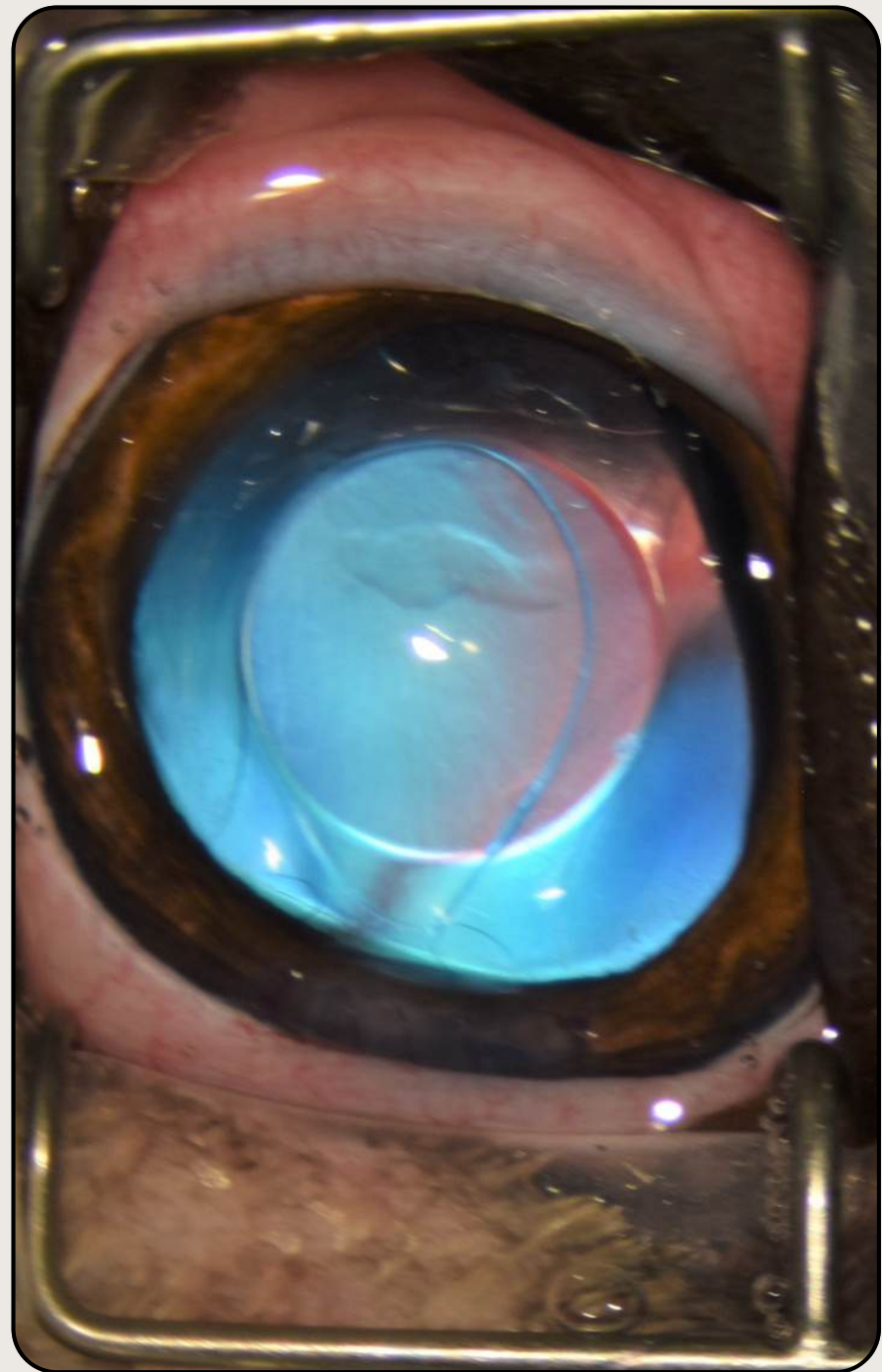

AFTER

This dog underwent cataract removal and artificial lens placement. Notice the improvement in clarity and the newly placed artificial lens.

CATARACT SURGERY



BEFORE

AFTER

This blind dog underwent vision-restoring cataract removal with artificial lens placement.



CATARACT SURGERY



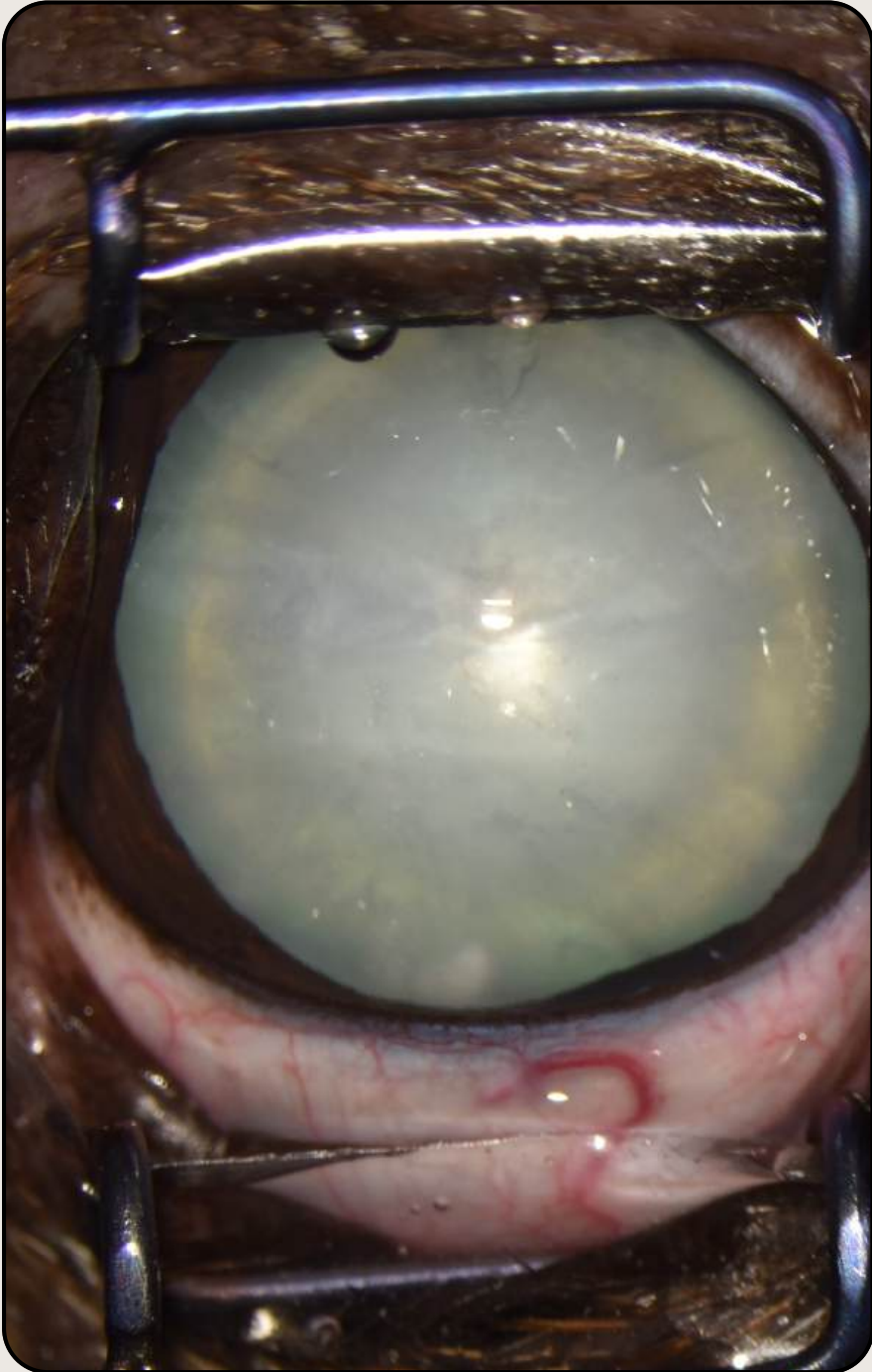

BEFORE



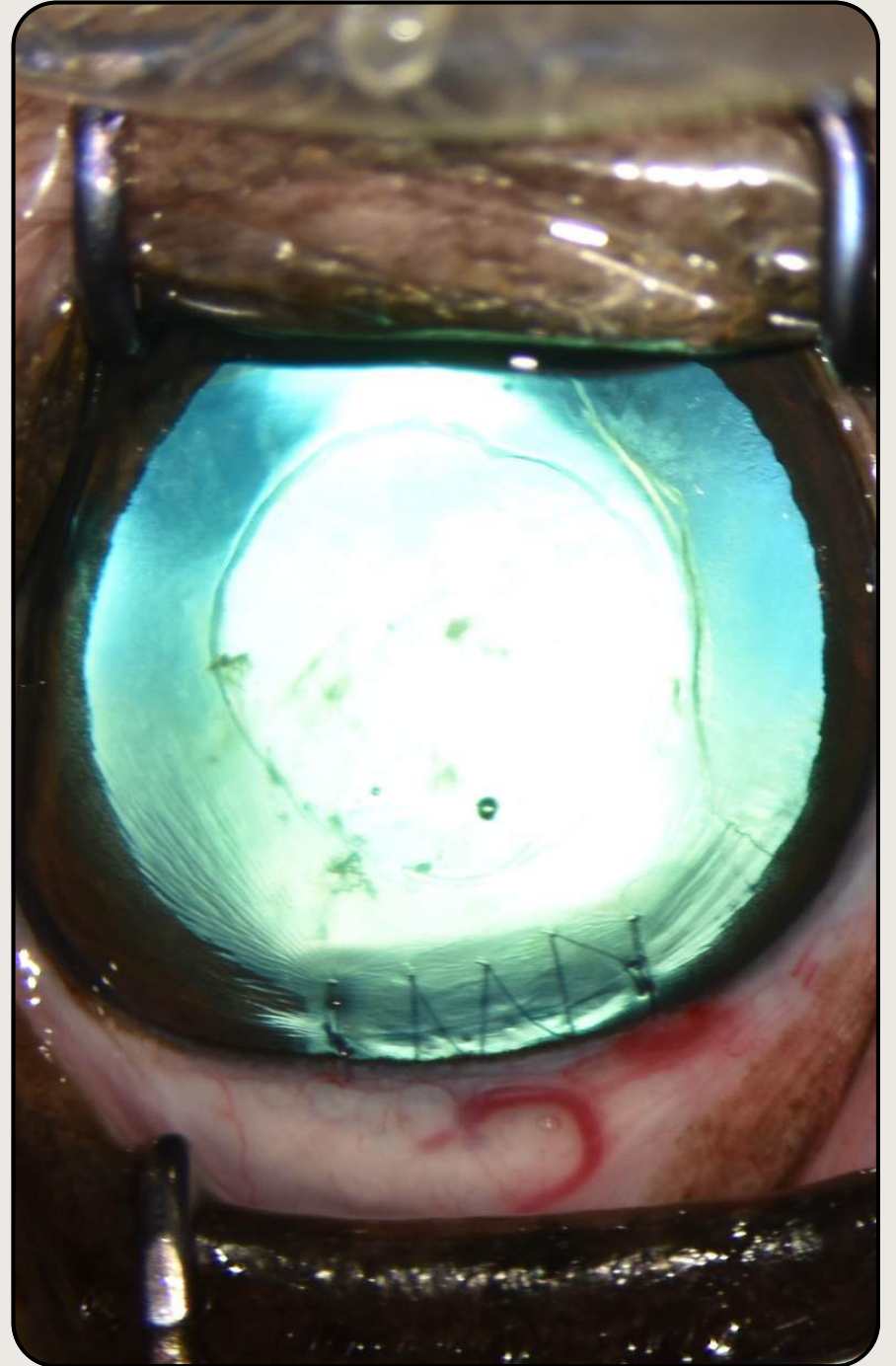

AFTER

The dog underwent routine cataract removal and artificial lens placement. Notice the improvement in clarity.



CATARACT SURGERY



BEFORE

AFTER

This terrier experienced rapidly blinding cataracts due to diabetes mellitus. Cataract removal was performed to restore clarity and an artificial lens was placed in each eye to improve acuity.



CATARACT SURGERY



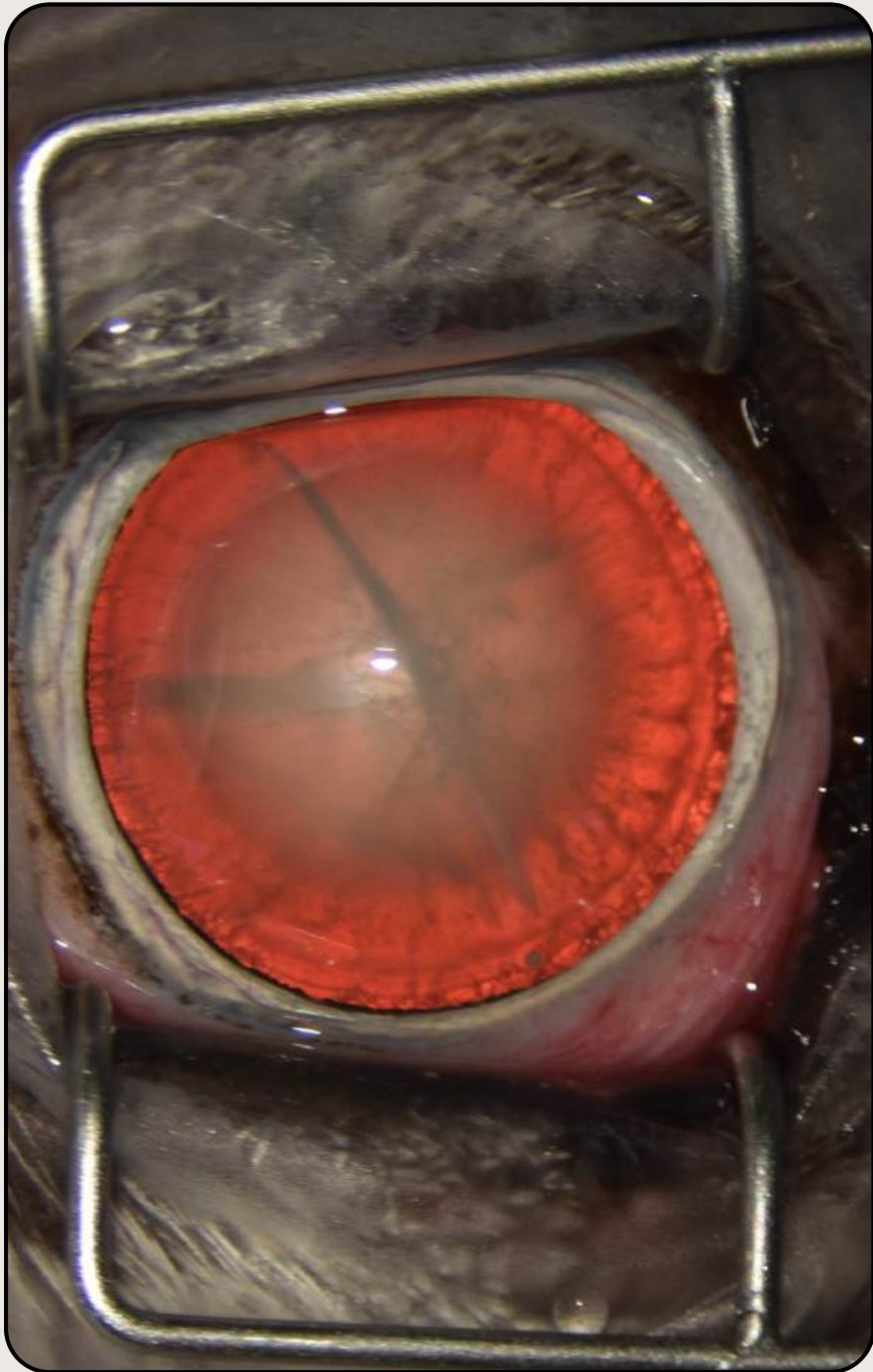

BEFORE



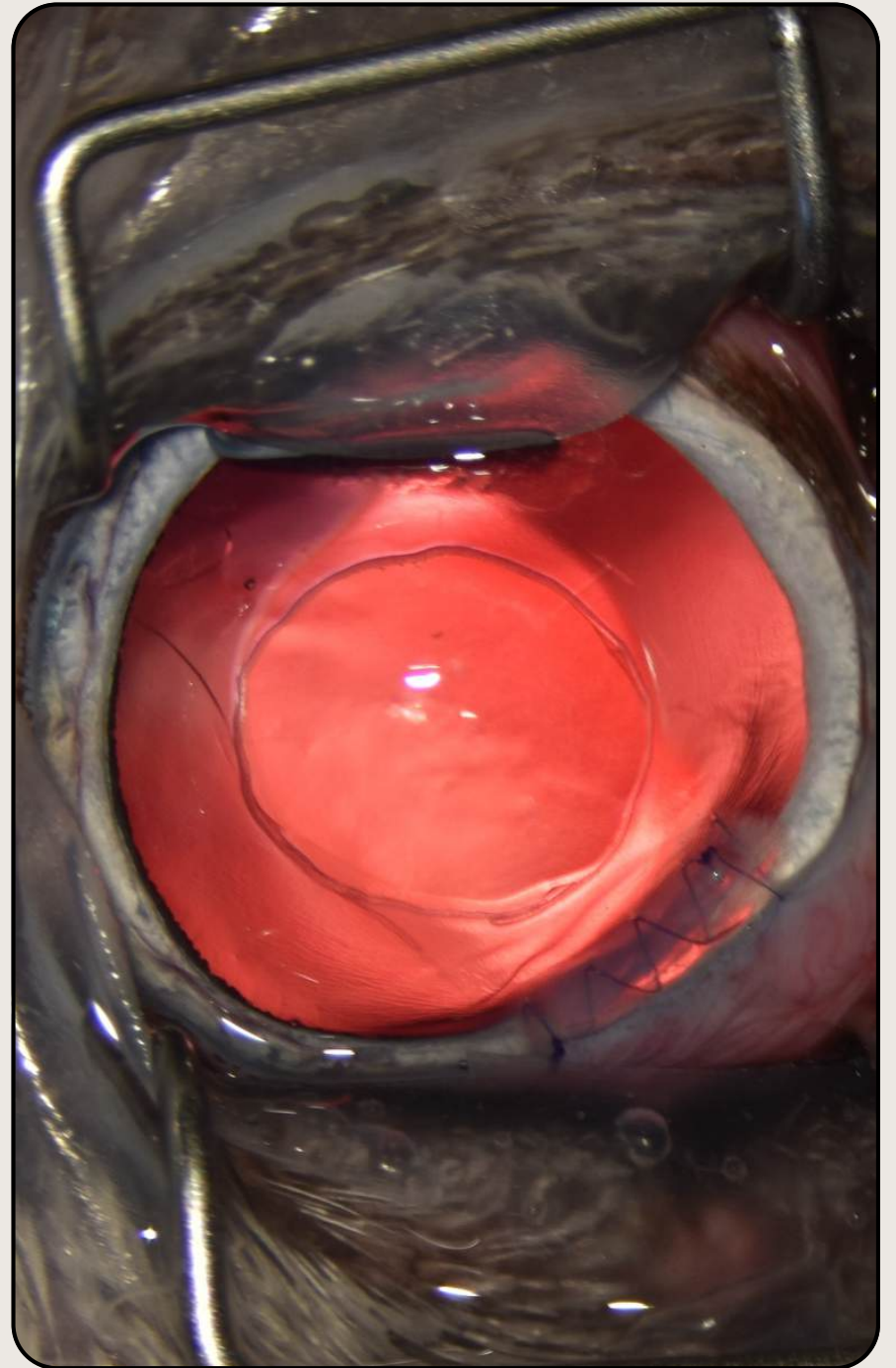

AFTER

This young, blue-eyed Siberian Husky experienced rapid-onset genetic cataracts, resulting in poor vision in both eyes. Routine cataract removal with artificial lens placement was performed.



CATARACT SURGERY



BEFORE

AFTER

This middle-aged Yorkie experienced slowly progressive cataracts, which eventually caused blindness. Cataract removal with artificial lens placement was performed in each eye to restore vision.



CATARACT SURGERY



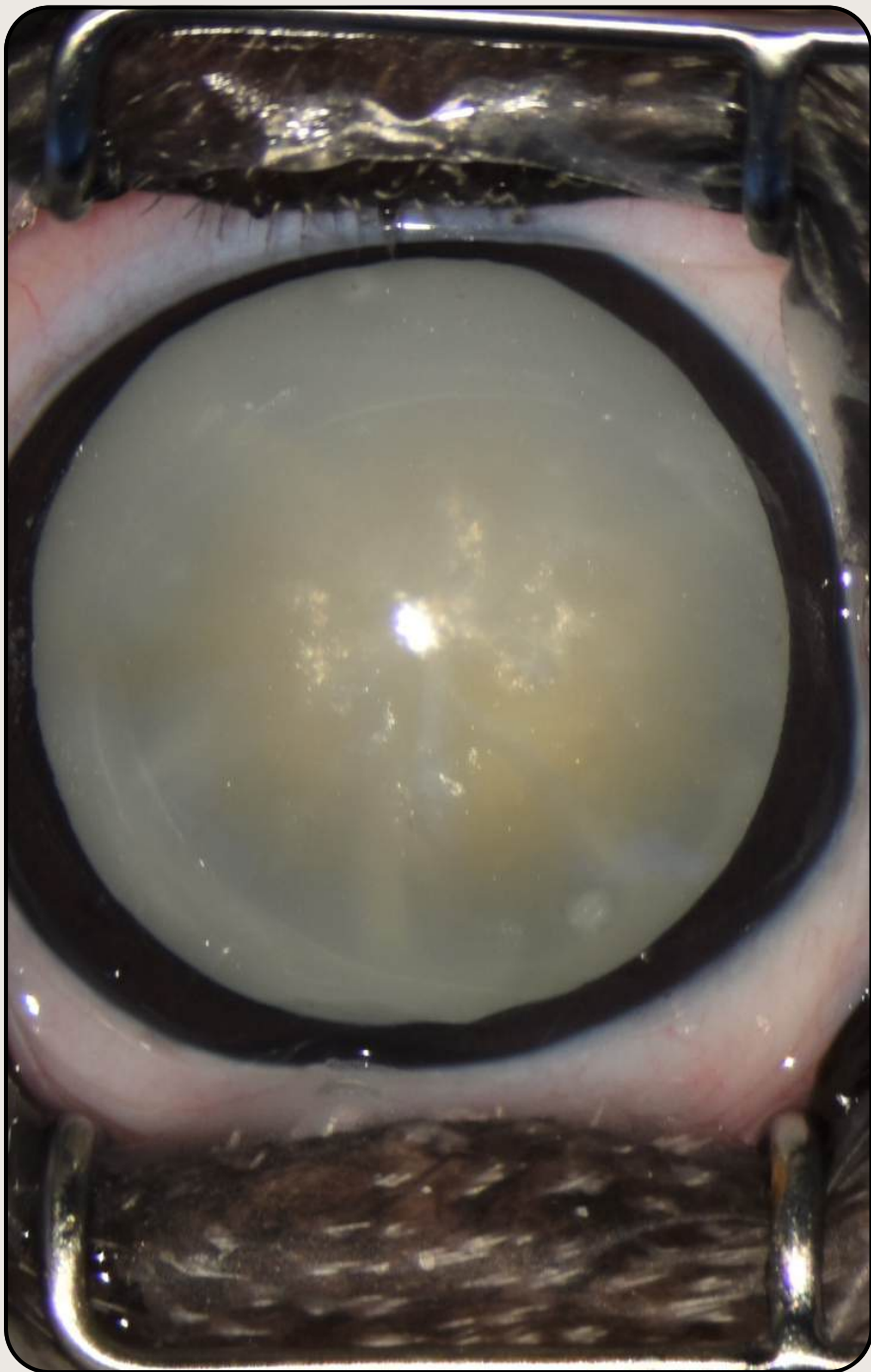

BEFORE



AFTER

This senior dog had a long-standing, very dense cataract resulting in minimal vision. Notice the improvement in clarity and the newly placed artificial lens.

CATARACT SURGERY



BEFORE

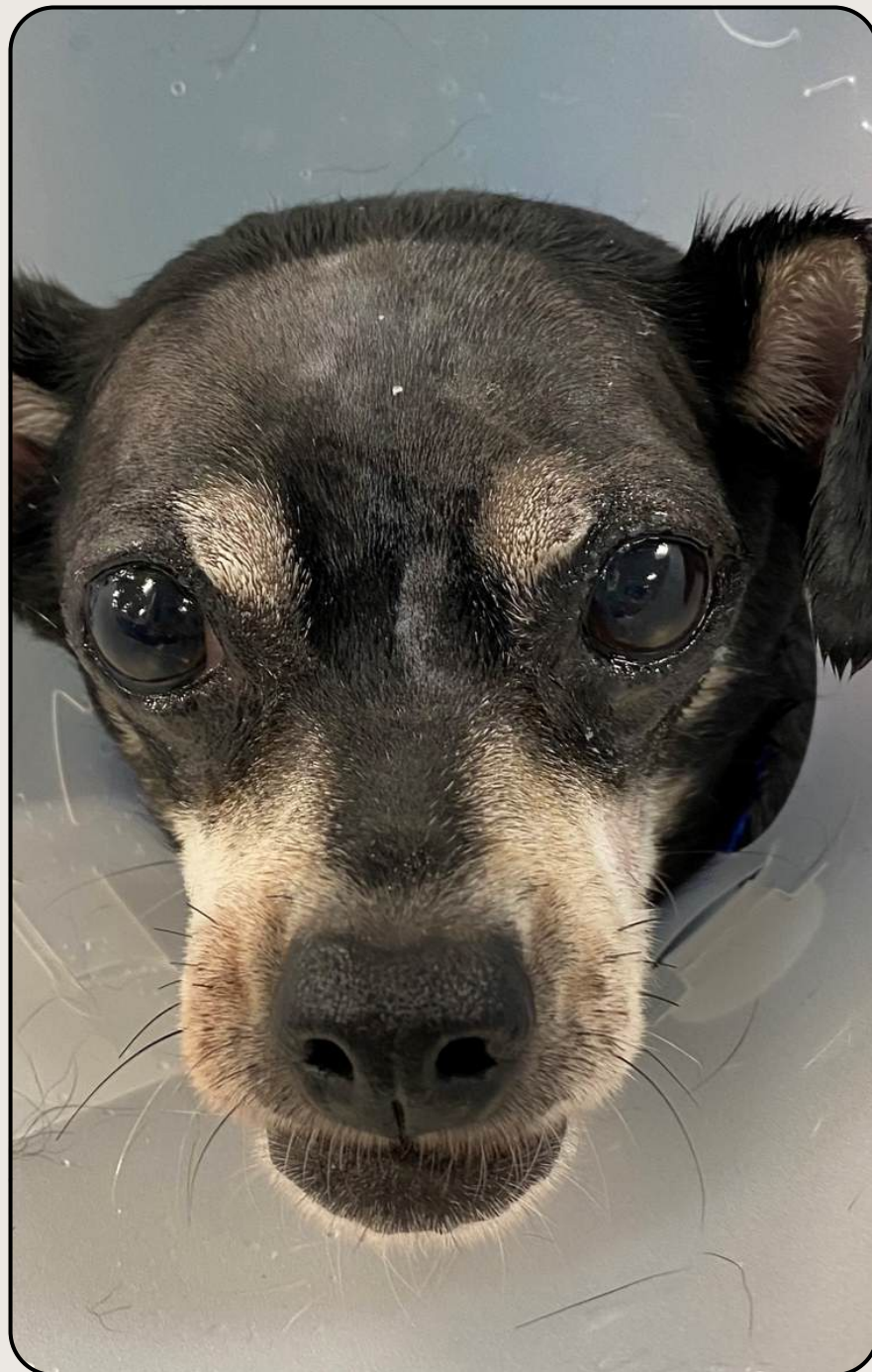

AFTER

This dog underwent routine cataract removal with artificial lens placement. The “after” image was taken immediately after the surgery.





CATARACT SURGERY



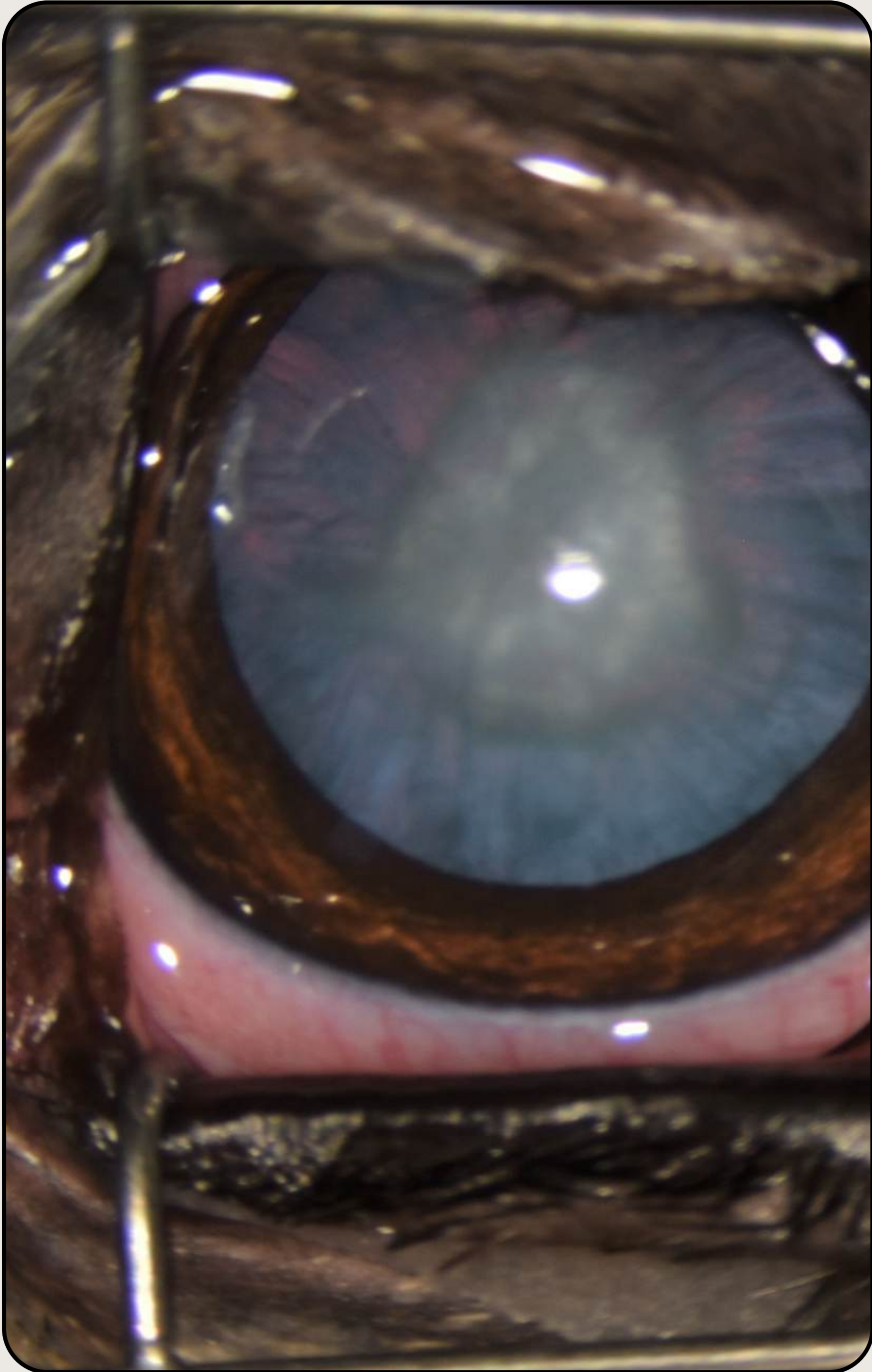

BEFORE

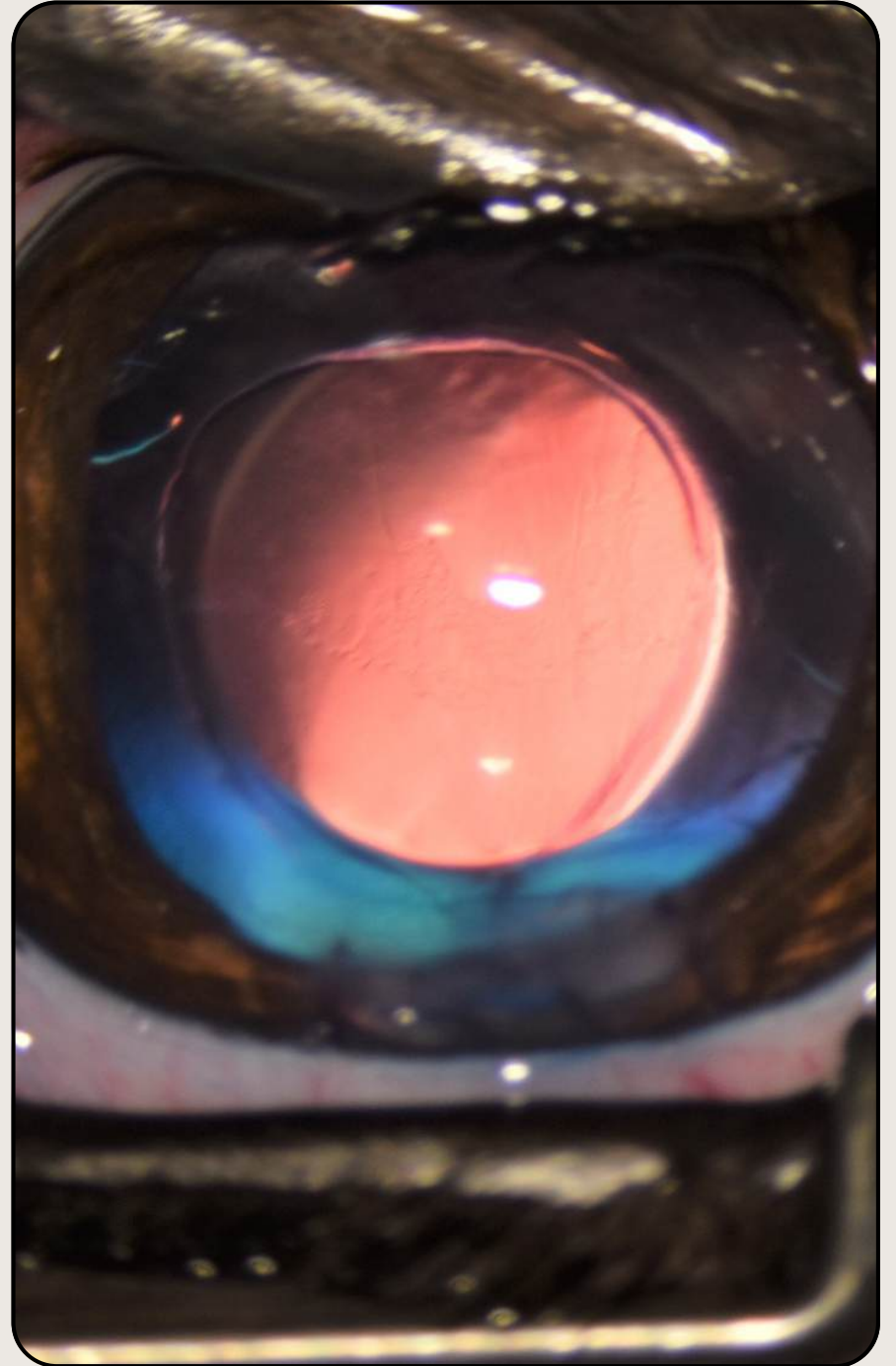

AFTER

This dog underwent routine cataract removal with artificial lens placement. Notice the improvement in clarity.





CATARACT SURGERY



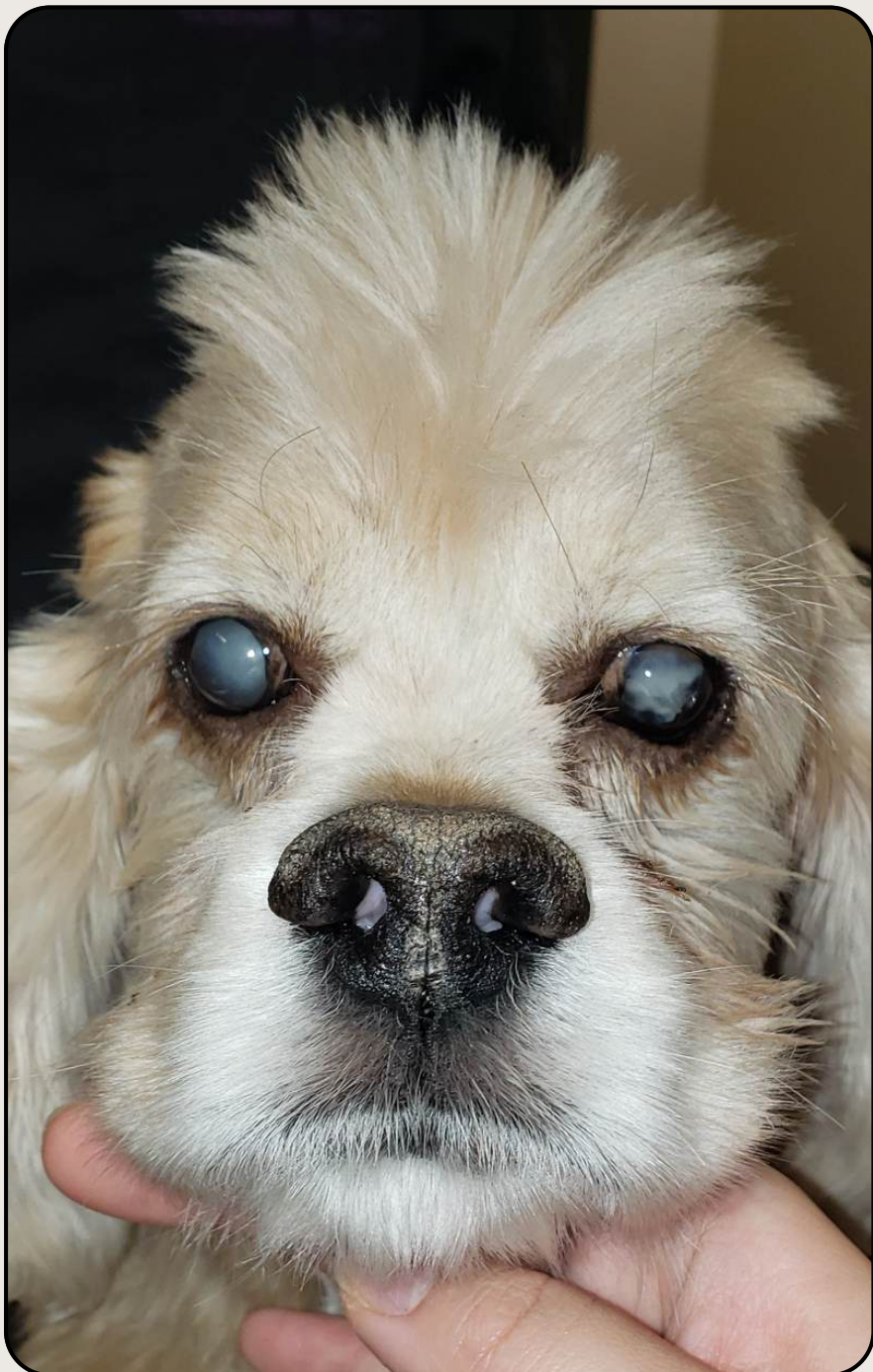

BEFORE

AFTER

This Cocker Spaniel underwent routine cataract surgery after experiencing vision loss due to genetic cataracts.



CATARACT SURGERY



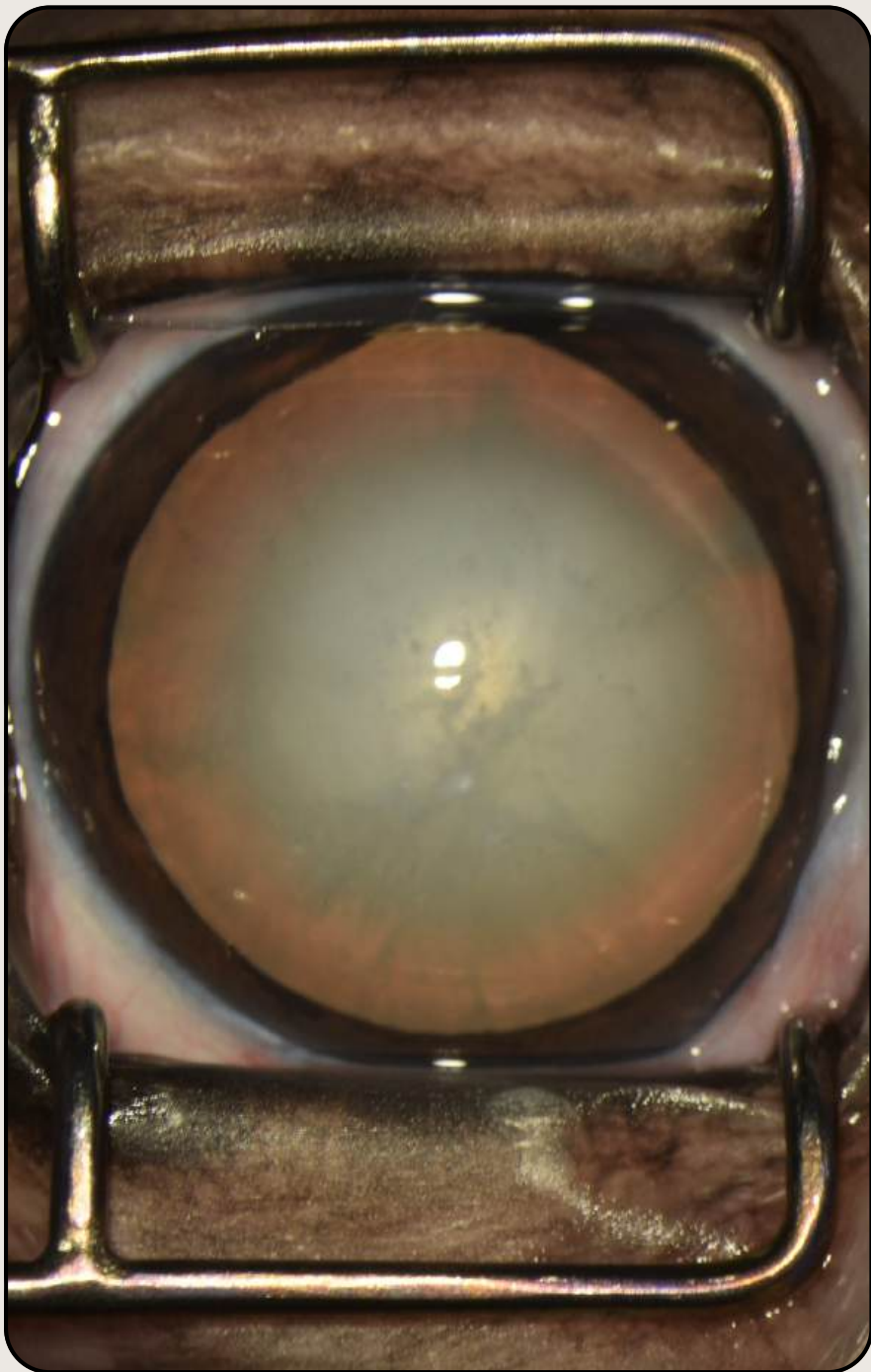

BEFORE



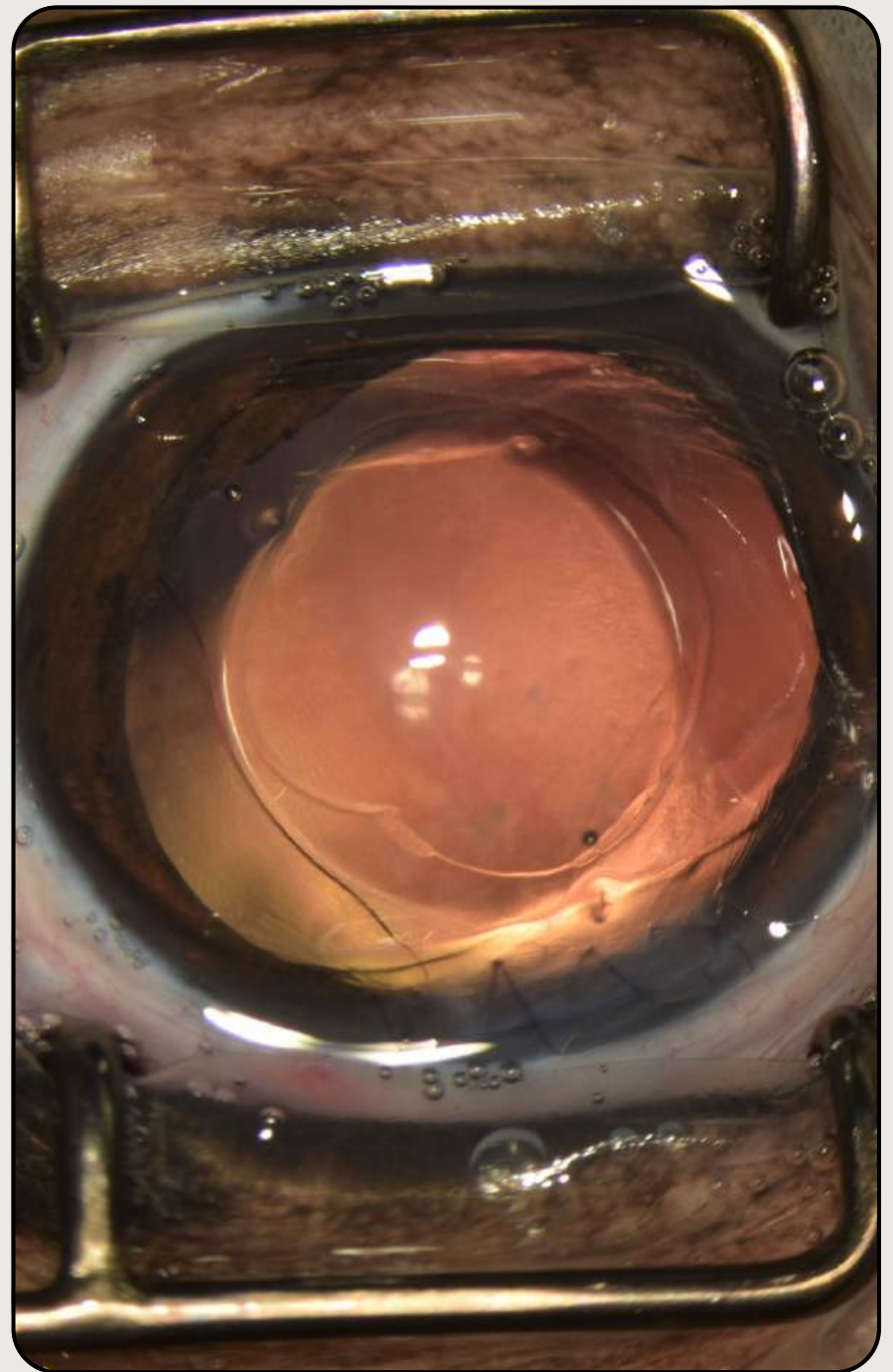

AFTER

This dog underwent routine cataract removal with artificial lens placement. Notice the improvement in clarity and newly placed artificial lens.