ENUCLEATION



BEFORE

AFTER

This dog underwent surgical eye removal to relieve pain from refractory glaucoma.



ENUCLEATION



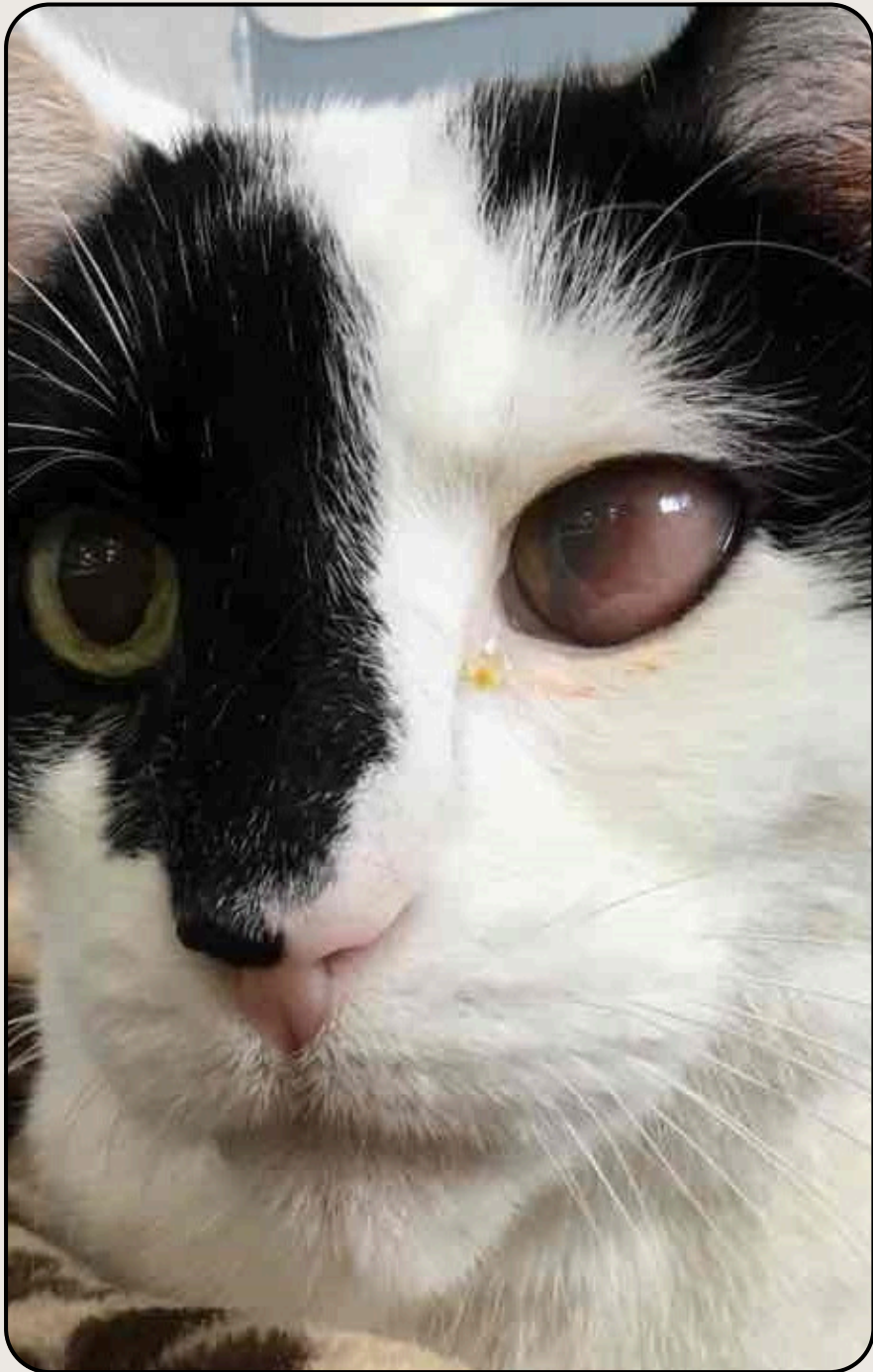

BEFORE



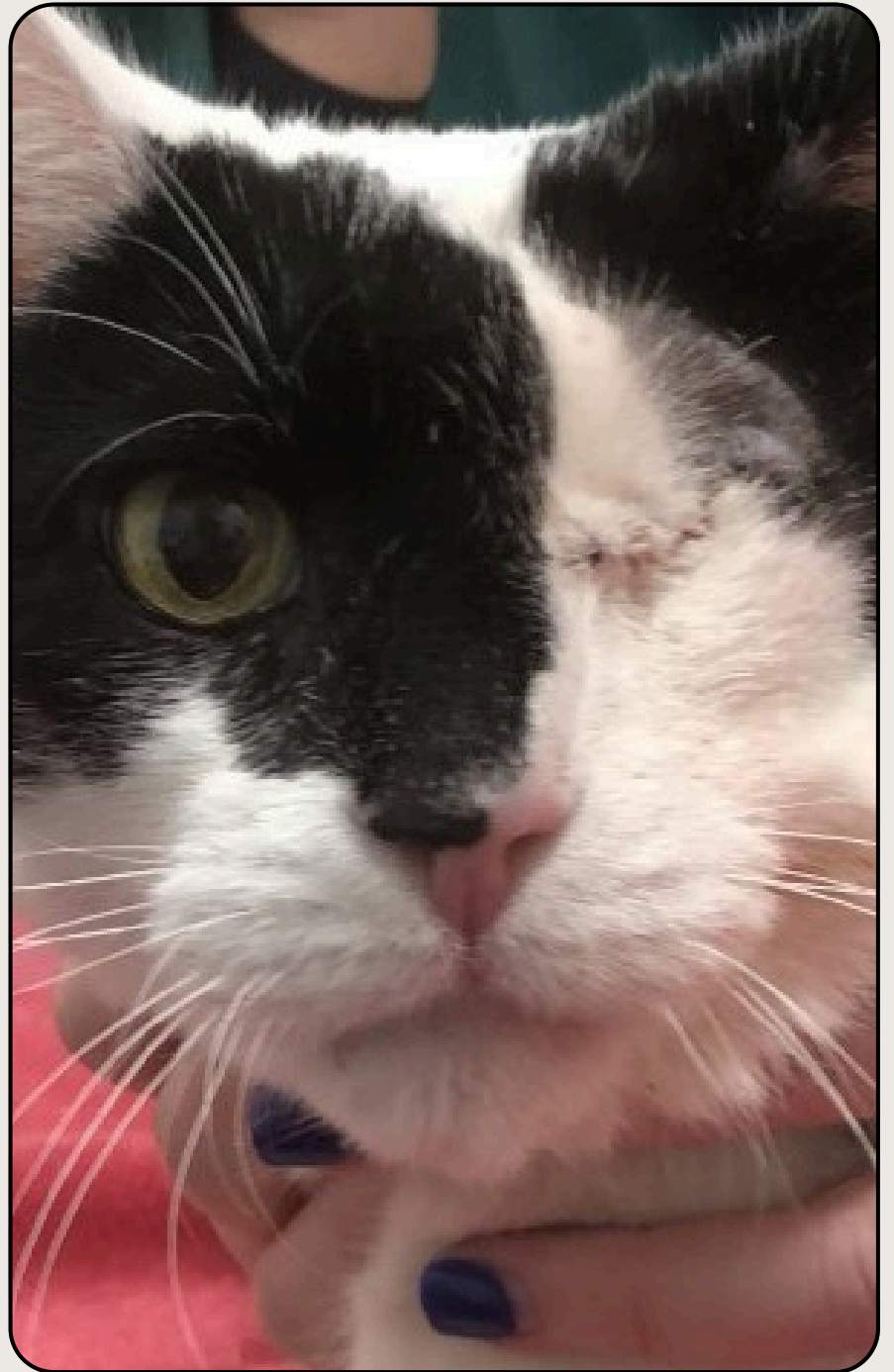

AFTER

This cat underwent surgical eye removal due to an intraocular tumor.

ENUCLEATION



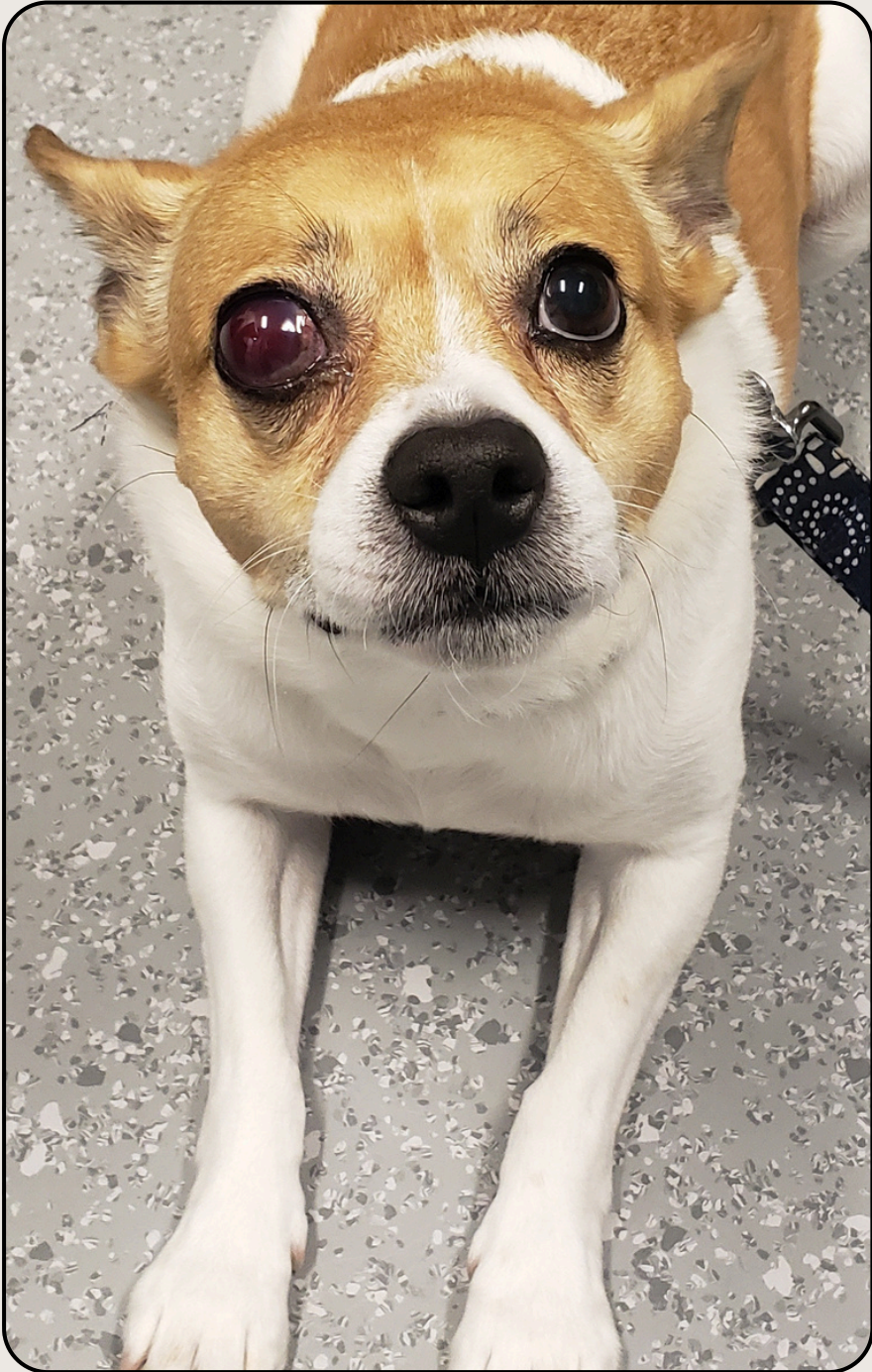

BEFORE

AFTER

This dog underwent surgical eye removal to relieve pain from refractory glaucoma.



ENUCLEATION



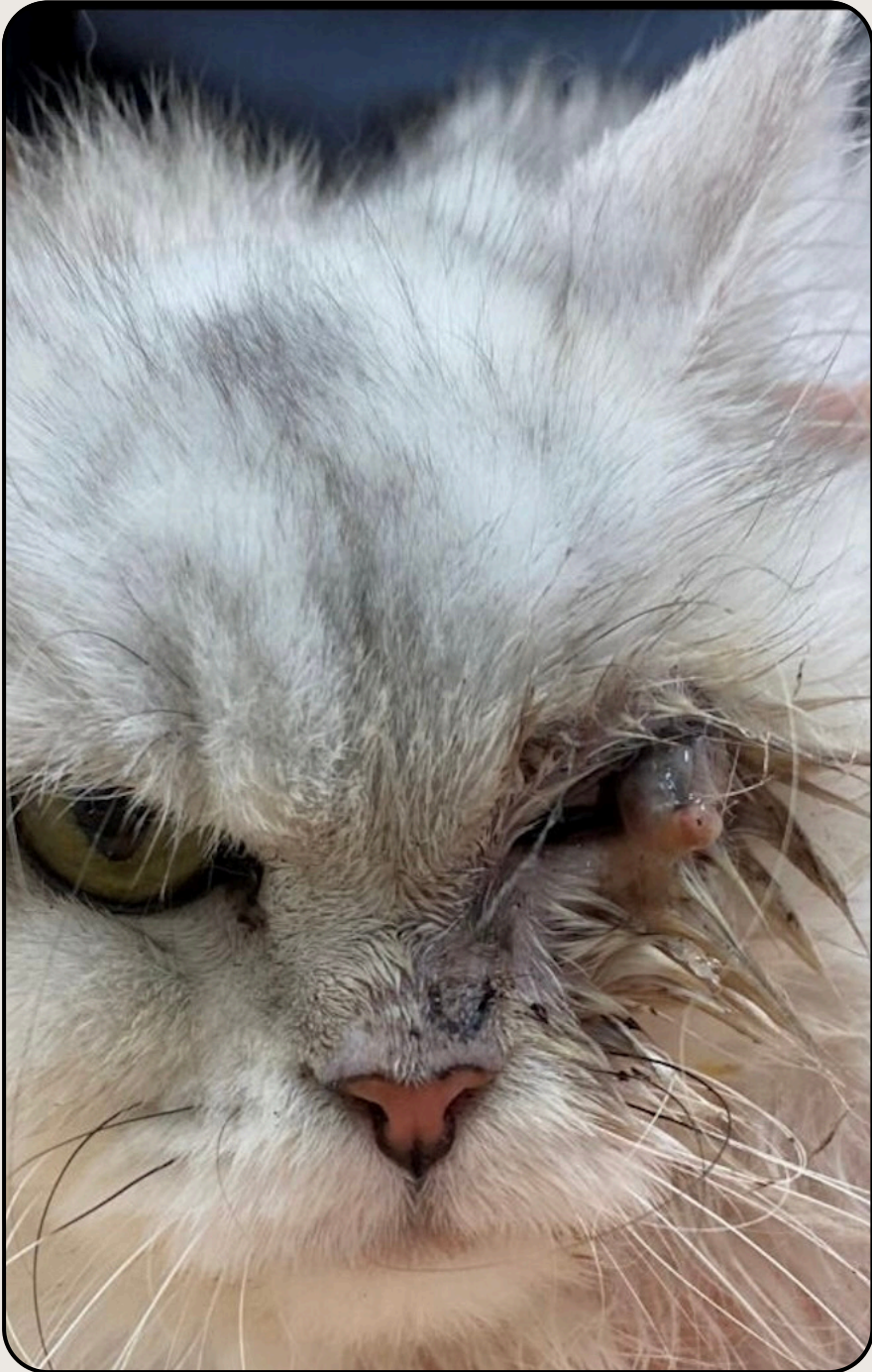

BEFORE



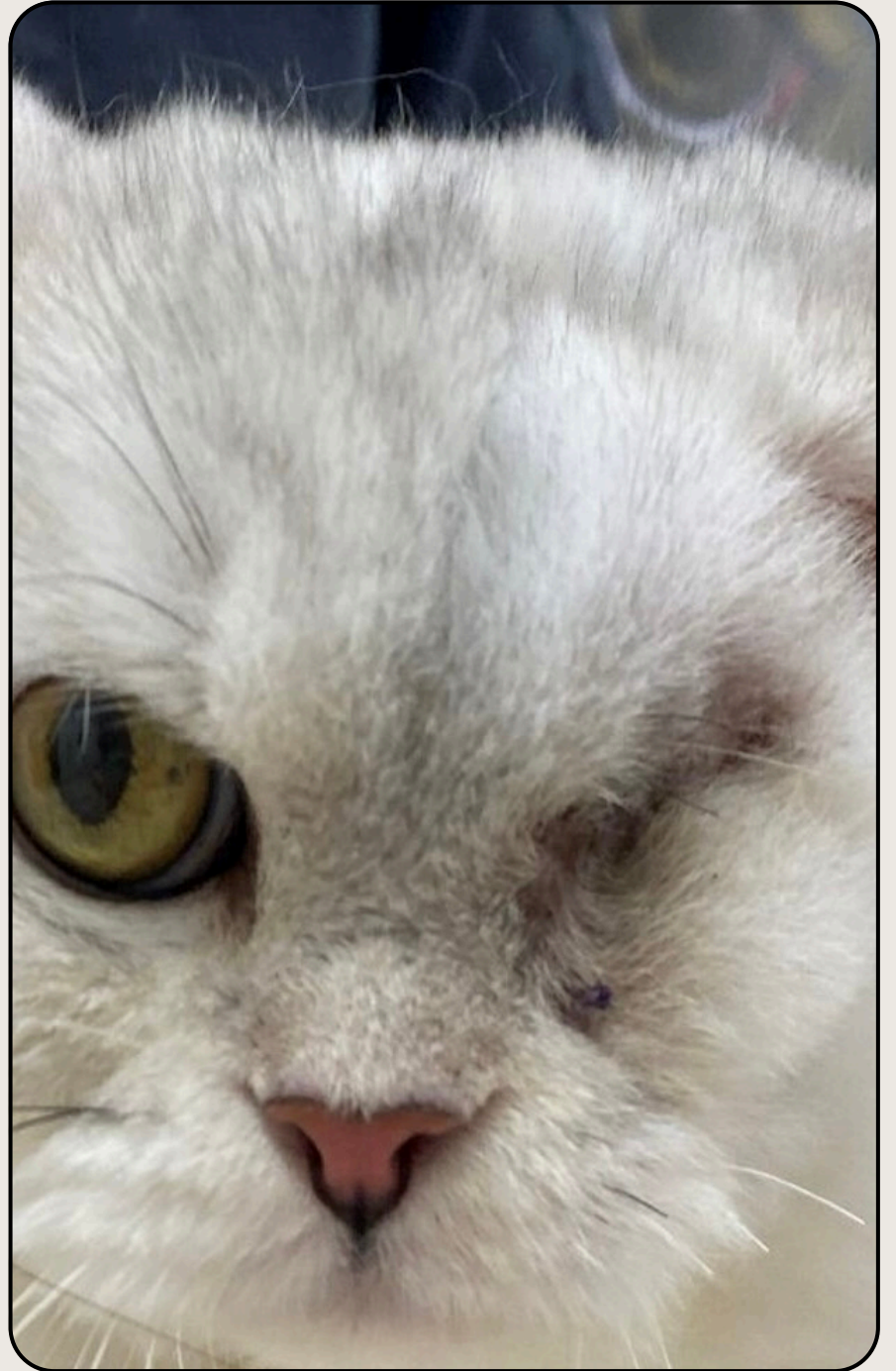

AFTER

This cat underwent surgical eye removal to relieve pain from a large corneal perforation.

